

Research Journal of Recent Sciences Vol. 1(5), 8-13, May (2012)

Effects of Ethanol Extracts of Healthy and Infected *Panicum maximum* (Jacq.) Floret on liver and kidney function profile and histopathology in *Sprague-dawley* rats

Kanife U.C.¹*, Odesanmi O.S.², Adekunle A.A.³ and Doherty V.F.⁴

¹Department of Biological Sciences, Yaba College of Technology P.M.B 2011, Yaba Lagos, NIGERIA
 ²Department of Biochemistry, College of Medicine University of Lagos, NIGERIA
 ³Department of Botany, University of Lagos, NIGERIA
 ⁴Department of Biological Sciences, Yaba College of Technology P.M.B 2011, Yaba Lagos, NIGERIA

Available online at: <u>www.isca.in</u>

(Received 14th February 2012, revised 9th March 2012, accepted 28th March 2012)

Abstract

There is concern that consumption of infected of infected Panicum maximum florets may result in poisoning in livestock. This study investigated the effects of ethanol extracts of healthy and infected P. maximum florets (Poaceae) on selected indices of liver and kidney functions, haematological and histopathological parameters in female Sprague-Dawley rats. The rats were fed with different doses of lyophilized extracts for 21 days and effect of the plant on tissues of liver and kidney were macroscopically examined. Also the effects on the biochemical and haematological parameters were evaluated. The healthy floret extract significantly reduced (P < 0.05) aspertate aminotransferases(AST), alanine aminotransferases(ALT), and alkaline phosphatase (ALP), creatinine, urea, albumin and total protein at moderate to high doses. There were no significant changes in red blood cell (RBC), haemoglobin levels (HB) and packed cell volume (PCV) when compared with control. The infected floret extract significantly reduced ALT, AST and ALP at low to moderate (100 - 500mg /kg body weight) but induced significant increase in ALT level at the highest dose of 750mg/kg body weight when compared with control. Total protein and creatinine levels were not significantly (P < 0.05) affected while urea level was reduced at all doses. Red blood cell, HB and PCV increased as doses increased. Histopathological examination revealed marked pathological lesions on liver and kidney. Phytochemical screening revealed presence of alkaloids, tannins, saponins and flavonoids.

Keywords: Panicum maximum, histopathology ,liver, phytochemical, Sprague- dawley.

Introduction

Panicum maximum (Jacq.) (poaceae) is indigenous to Africa and widely distributed throughout the tropics and subtropics. This plant belongs to family poaceae, subfamily paniciodeae and tribe paniceae which is highly diverse in morphological and physiological characters^{1,2,3}.

Ethanolic leaf extract of *P. maximum* showed antidiabetic and antibacterial activities against clinically important microbial pathogens has also been reported suggesting that this plant can be used in treating diseases caused by these pathogens⁴. *Panicum maximum* has also been reported to be used as folk remedy for tympanitis in cattle⁵. *Panicum maximum* is the best forage and pasture grass in the tropics. The grass is droughtresistant and has been reported to be highly nutritive, palatable and acceptable to livestock^{6,7,8,9}. Fungal attack of parts of *P. maximum* (stem, leaves and florets) has been reported by several workers. *Cercospora fusimaculans* and *Fusarium* spp attack the stem causing stem blight, *Phyllachora* spp causes black spots (tar spots) while *Curvularia* spp and *Colletotrichum* graminicola cause leaf spot disease. Smut disease of the floret is caused by *Tilletia ayresii*. During infection by this fungus, it colonizes the ovary and replaces the contents with fungal mycelia and spores^{10,11,12}. *P. maximum* is often grazed upon by carmels, horses and sheeps and since these animals do not discriminate between infected and health plants during grazing, naturally infected grass forms part of their diet. Studies have shown that ingestion of infected grass often result in changes in physiology of the animals probably due to presence of toxic substances in the infected grasses^{13,14}. The present study, was designed to investigate the effect of ethanolic floret extracts of healthy and infected *P. maximum* on indices of liver and kidney functions in experimental animals.

Material and methods

Collection of plant material: Fresh, healthy and infected *P. maximum* florets were collected within the premises of main campus of University of Lagos, Akoka, Nigeria during the months of June-November (2006-2010) and were authenticated by Prof. Olowokudejo of the Department of Botany, University

of Lagos. The voucher specimen (LUTH 3687) was deposited in University of Lagos herbarium. Diseased florets were confirmed by a Mycologist in University of Lagos, Nigeria.

Preparation of extract: Two kilogrammes samples of dried powdered healthy and infected floret was extracted separately with ethanol $(80\%)^{15}$. Each was soaked in the solvent for 7 days with constant stirring. The extracts were filtered with Whatman no 1 filter paper and the resulting filterate were concentrated in the rotatory evaporator under reduced pressure and controlled temperature $(40^{\circ}C)$. The dried solid product was weighed to give yields of 4.5% and 0.9% for healthy extracts and infected extracts respectively.

Phytochemcial Screening: The plant extracts were subjected to phytochemcial screening for alkaloids, saponins, flavonoids and tannins ^{16,17}.

Animal Management and Extract Administration: Forty – five female Sprague-Dawley rats weighing 160-200g obtained from animal house of College of Medicine. University of Lagos .were housed in clean metabolic cages of dimensions 90cm x 40cm x 35cm contained in a well ventilated laboratory at temperature 28 ± 37^{0C} ; photoperiod; 12h natural light and 12hr dark. The rats were completely randomized into nine groups of five each and acclimatized for two weeks. The animals were fed with standard rat chow (Nimeth livestock feeds, Ikeja) and water *ad libitum* and then fasted before drug administration.

The control group (group1) received 0.5ml of vehicle (0.5% Tween 80 solution) orally once a day for 21 days. The 1st four treated groups (groups 2-5) received 100, 250, 500 and 750 mg/kg body weight doses of healthy floret extract while groups 6-9 received similar doses of infected floret extract respectively for 21days ^{18,19}.

Drugs were withdrawn on the 21st day and animals were fasted overnight (18hr). All animals were sacrificed by cervical dislocation. Blood was collected via cardiac puncture into heparinized capillary tubes for analysis of haematological parameters and EDTA and plain bottles for collection of plasma and serum respectively for biochemical estimations^{20,21}.

Histological preparation: Histological tissue studies of liver and kidney from each animal group were fixed in 10% formaldehyde and processed for haematoxylin eosin staining. Photomicrographs of the prepared slides haematoxylin –eosin stained tissue sections were taken with a camera attached to the compound light microscope in the Department of Mobid anatomy, College of medicine, University of Lagos.

Statistical analysis: The SPSS (version 11.0) software was employed for data entry and validation. Statistical analysis of data was carried out using the Students t-test. A p < 0.05 was considered statistically significant.

Results and discussion

The percentage yield of extract was 4.5% and 0.9% for healthy extracts and infected extracts respectively. Phytochemical screening of the plant extracts revealed the presence of alkaloids, saponins, tannins and flavonoids in both the healthy and infected florets. However, there was a significant increase in the concentrations of the secondary metabolites, particularly the alkaloid and tannin content in the infected floret compared to the healthy 22 (table 1 and 2). In the groups that were treated with healthy floret extracts there was significant reduction in AST at all doses when compared with control (Table 2). Activity of ALT increased significantly (p < 0.05) in animals only at the highest dose of the extract. The extracts induced significant reduction in creatinine, urea and albumin levels when compared with control. Alkaline phosphatase level reduced at all doses of the extract. On the other hand, animals treated with infected floret extract produced marked reduction in AST and ALT at low to moderate doses but increased significantly only at the highest dose. The level of ALP decreased significantly (p < 0.05) at all the doses. Creatinine and total protein were not affected while marked reduction of urea occurred at all doses administered. The healthy floret extract did not reduce levels of RBC, HB and PCV while infected floret extract increased the level of red blood cell, haemoglobin and packed cell volume when compared with control. Histopathological studies of the tissue sections of the liver and kidney of rats administered with healthy extract showed no gross tissue damage at all doses (100-750mg/kg body weight) when compared with the control rats while the infected extracts altered the anatomical structure of liver and kidney only at highest dose (750mg/kg body weight) of the extract (Figures 1-4).

At low to moderate doses(100-500mg/kg body weight) of the infected extract the liver sections showed normal plates of hepatocytes without congestion of the sinusoids nor necrosis of the cells while at highest dose (750mg/kg body weight) of the extract induced severe sinusoidal congestion. The kidney also showed normocellular glomerular tufts displayed on background containing tubules at low to moderate doses of the extract while at the highest dose there was congestion with distension of vascular channels with blood. High density lypoprotein cholesterol (HDL – Chol) and low density lypotprotein cholesterol (LDL – Chol) were not significantly affected. However the total cholesterol level reduced significantly.

The liver and kidney are known to play significant roles in various metabolic processes. The liver play important role in xenobiotic function and the kidneys are the main organs involved in drug elimination, therefore it is particularly exposed to the toxic effect of exogenous compounds. The transaminases (AST and ALT) are two enzymes that are associated with hepaticellular damage and so are used as biomarkers for predicting possible toxicity²³. Although both are common liver enzymes and their concentration in hepatocytes is high, only

ALT is remarkably specific for liver function since AST is mostly present in myocardium, skeletal muscles, brain and kidneys²⁴.

Damage to parenchyma liver cells or hepatic cell due to the presence of drugs or toxic substances often result in elevation in both of these transaminases in the serum. Therefore enzyme measurement provides a valuable tool for clinical diagnosis of liver damage as well as toxicity studies²⁵. Mild elevation of alkaline phosphatase has been reported to be associated with liver injury or myocardial infarction²⁶.

From this study, reduction of AST and ALP at all doses of infected floret extract and ALT only at low dose suggests that there was no liver damage. However, an increase of ALT at the highest dose of these extract indicates nephrotoxicity²⁷. Significant reduction in creatinine, urea and albumin level indicates that the kidney function was not impaired.

Loss of liver lobular radiation, obliteration of sinusoids and agglutination of cells with clumps of blood which occurred after feeding the guinea pig in other works with large quantity of infected grass could be as a result of haemorrhage in the liver. Non- reduction of red blood cell, haemoglobin and packed cell volume by healthy and infected floret extracts indicate that the extracts did not regenerate anaemia²⁸. Increase in the percentage of RBC, HB and PCV suggests that RBC was not lysed which is often indicated by reduction of RBC. The presence of tannins in the extract which binds to protein and carbohydrate which are components of erythrocyte membrane and prevented breakdown of erythrocyte membrane may have contributed to non-lysing of red blood cell. Haemoglobin metabolism was however not adversely affected.

Since the levels of AST and ALT showed no appreciable increase except at the highest dose, it implies that the extract can cause damage only at very high consumption of the infected grasses. The non –significant adverse effect of the extracts on creatinine, urea and albumin showed that the renal function was not affected. However, reduction of protein at the highest dose of the extract is sign of renal impairment. This result is confirmed by the histology study of liver and kidney which showed pathological changes only in animals that were treated with high doses of extracts. The pathological effects of the extracts suggest that the extracts contain high concentration of toxic substances at high dose while a significant decrease in plasma total cholesterol level might be due to the presence of hypolipidermic agents in the extract²⁹.

Conclusion

The ethanolic extract of healthy and infected Panicum maximum florets exhibits selective toxicity in Sprague-dawley rats. It is suggested that intake of the extracts should be in low to moderate doses.

Acknowlegdement

I wish to appreciate World Bank for providing research grant used for these studies. I also thank Dr. Awobajo of Department of physiology and Dr. Steve Ogbonnia of Department of Pharmacognosy, College of Medicine and University of Lagos, Nigeria for providing laboratory facilities and experimental animals used for these studies.

References

- 1. Arokhesi G.E., Fungal diseases of aerial parts of *Panicum maximum* Jacq. Ph.D Thesis University of Lagos, 144 (1997)
- 2. Giussani L.M., Cota-Sanchez, S.H., Cota-Sanchez., Zuwaga F.O., and Kellogg, E.A., A molecular phylogeny of the grass subfamily panicoideae (Poaceae) shows multiple origins of C_4 photosynthesis, *Ame. J. of Bot.*, **88**, 1993 – 2012 (**2001**)
- 3. Zuloaga F.O., Morrore O. and Gussani L.M., Cladistic analysis of the paniceae: a preliminary approach, In: *Grass systematic and evolution*, S.W.L, Jacobs and J. Euerett (Eds.) CSIRO, Collingwood, 123-135 (**2000**)
- 4. Doss A., Parivuguna V., Vijayasanthi M. and Surendran S., Antibacterial evaluation and phytochemical analysis of certain medicinal plantsb *J. of Res. in Bio.* **1**, 24-29 (**2011**)
- 5. Bogdan A.V., *Tropical and Fodder plant*. First Edition, Longman publishing company, New York, 191 (**1977**)
- Lenne J.M. and Sonoda R.M., Tropical pasture pathology: A Pioneering and Challenging Endeavour, *P. Dis.*, 74, 945-951 (1990)
- Aganga A.A. and Tshwenyane S., Potentials of Guinea grass (*Panicum maximum*) as forage crop in livestock production, *Pak. J. of Nut.* 3(1), 1-4 (2004)
- 8. Sodeinde F.G., Adeleye I.O.A., Asaohi V.O., Amao S.R. and Laniran I., Yield, mineral content and nutritive value of *Panicum maximum* Cv T58 in the derived Savanna Zone of Nigeria, *Res. J. of Bio. Sci.*, **1**(1), 56 59 (**2006**)
- Oderinde J.A. and Babayemi O.J., Comparative studies on yield and chemical composition of *Panicum maximum* and *Andropogon gayanus* as influenced by *Tephrosia candida* and *Leucaena leucocephala*, *Livestock Res. for R. Dev.*, 20(2), 1 9 (2008)
- 10. Mabadeje S., *Fusarium* leaf spot of *Panicum maximum* Jacq, *Nig. J. of Sci.*, **12**, 89 91 (**1978**)
- 11. Vanky K. and Bauer R., Conidiophoromyces, A new genus of ustilaginales, *Mycotaxon* **52**, 427 436 (**1992**)

- Piepenbring M., Smut fungi: Ustilaginales and Microbotyales, basidiomycota in Panama, *Rev. Biol Trop.* 49(2), 411 – 428 (2000)
- 13. Woolf A., Witchcraft or mycotoxin? The salem witch trials., *J. of Clin. Toxi.*, **38(4)**, 457 460 (**2000**)
- 14. Tudzynski P., Correia T. and Keller, Biotechnology and Genetics of Ergot Alkaloids, *J. of Psych. Drugs*, **57**, 93 65 (**2001**)
- 15. Sofowora A., *Medicinal Plants and Traditional Medicine in Africa*, John Wiley and Sons Ltd, Chichester, 256 pp (1982)
- Harborne J.B., *Phytochemical methods: A guide to modern techniques of plant analysis*, Chapman and Hill, London, 279 (1998)
- Evans W.C., *Trease and Evans' Pharmacognosy*, Thirteen Edition, Balliere Tindall, Macmillian Publisher, London, 474 (1989)
- Pieme C.A., Peniap V.N., Nkegoum B., Taziebou C.L. and Ngongang J., Evaluation of acute and subacute toxicities of aqueous ethanolic extract of leaves of *Roxb sp.* (L) (Ceasalpiniaceae), *Afri. J. Biotechnol.*, 5(3), 283-289 (2006)
- Mythlypriya R., Shanthi P. and Sachdanandam P., Oral acute and subacute toxicity studies with Kalpamruthaa, a modified indigenous preparation on rats, *J. of Health Sci.*, 53(4), 351-358 (2007)
- 20. Wasan K.M., Najafi S., Wong J. and Knory M., Assessing plasma lipid levels, body weight and hepatic and renal toxicity following chronic oral administration of a water soluble phytosanol compound FM-VPA to gerbils, *J. Pharm. Sci.* **4(3)**, 228-234 (**2001**)
- 21. Sushruta K., Satyanarayana S., Srinivas N. and Sekhar R.J., Evaluation of the blood glucose reducing effects of aqueous extracts of selected Umbelliferous friuts used in

culinary practice, *Trop. J. of Pharm. Res.* **5(2)**, 613-617 (2006)

- 22. Kanife U.C., Potentials of alkaloids from *Panicum* maximum florets infected with the fungus *Tilletia ayresii* in controlling uterine contraction in Sprague- dawley rats, Ph.D Thesis University of Lagos, 181(**2011**)
- 23. Ojiako O.A. and Nwanyo H.U., Is *Vernonia amygdalina* hepatotoxic or hepatoprotective? Response from biochemical and toxicity studies in rats., *A. J. Biotech.* **5(10)**, 745-750 (**2006**)
- 24. Withawaskul P., Ampai P., Kayanapothi D. and Taesothikul L., Acute and subacute toxicities of saponin mixture isolated from *Schefflera lencantha., J. of Ethnopharm.*, **89**, 115-121 (**2003**)
- 25. Ashafa A.O.T., Yakubu M.T., Grieson D.S. and Afolayan A.J., Toxicological evaluation of the aqueousextract of Felicia muricata Thunb, Leaves in Wistar rats, *Afri. J. Biotechnol.*, **6**, 949-954 **2009**)
- 26. Mahluli M., Toxicological and antifertility investigations of oleanolic acid in male vervet monkeys (*Clorocebus aethropis*) Ph.D Thesis, Discipline of Physiological Sciences, University of the Western cape, Bellville, 172 (2003)
- 27. Ogbonnia S., Adekunle A.A., Bosa M.K. and Enwuru V.N., Evaluation of acute and subacute toxicity of *Alstonia congensis* Engler (Apocynaceae) bark and *Xylopia aethiopica* (Dunci) A. Rich (Annonaceae) fruits mixtures used in the treatment of diabetes, *A. J. Biotech.*, **7(6)**, 701 705 (**2008**)
- Ogbonnia S.O., Mbaka G.O., Igbokwe N.H., Anyika E.N., Alli P. and Nwakakwa N., Antimicrobial evaluation, acute and subaromic toxicity studies of Leore Bitters, a Nigerian polyherbal formulation, in rodents, *Agri. and Bio. J. of North Ame.*, 1(3), 366 – 376 (2010)
- 29. Ellefson D.R and Caraway T.W., Lipids and lipoproteins, In: *Fundamentals of clinical chemistry*, Tietz, W.N. (ed.) Saunders company Philadelphinia, NewYork, 541(**1982**)

Phytochemical component	Healthy <i>P.maximum</i> Extract	Infected <i>P.maximum</i> extract
Alkaloids	+	++
Tannins	+	++
Saponins	++	+
Flavonoids	++	+

 Table – 1

 Phytochemical profile of ethanolic extracts of healthy and infected Panicum maximum florets

++=highly present, +=present

Table – 2

Phytochemical composition of aqueous, ethanol and chloroform extracts of healthy and infected Panicum maximum florets

Plant Extracts	Alkaloids%	Tannins%	Saponins%	Flavonoids%
Aqueous extract (healthy)	0.50	0.90	0.33	0.75
(infected)	0.98	1.07	0.74	1.01
Ethanol extract (healthy)	0.31	0.90	1.83	0.78
(Infected)	1.15	1.03	1.14	0.69
Chloroform extract (healthy)	0.41	0.19	1.93	nil
(infected)	1.07	0.92	0.29	nil

Table – 3

Effect of Ethanol extract of healthy *P.maximum* florets on parameters of Liver and kidney functions of Sprague-dawley rats

1415						
Parameters	Control (ml)	Infected Ethanol extract (mg/kg)				
	0.5(0.5%Tween80)	100	250	500	750	
AST(i.u/L)	148.6±1.10	117.80±0.00*	139.00±1.04*	116.00±0.11*	89.60±1.53*	
ALP(i.u/L)	290.01±0.59	262.70±0.67	174.04±0.46*	134.10±0.55*	121.10±1.00*	
ALT (i.u/L	150.00±0.58	100.40±1.00*	99.00±1.42*	73.00±2.03*	78.73±1.05*	
Creatinine (mg/L)	37.60±0.28	32.80±0.40	31.39±0.50	31.20±0.46	30.33±0.52	
Urea(mg/dL)	9.07±0.00	7.53 <u>+</u> 0.47*	8.07 <u>+</u> 0.18*	7.77±1.00*	6.78±1.22*	
Albulmin(g/dL)	40.26±0.31	34.77±1.36*	32.52±0.84*	31.50±0.40*	31.56 <u>+</u> 0.26*	
T.Protein (g/dL)	78.57±0.38	79.43 <u>+</u> 0.18	78.00 <u>+</u> 0.84	77.3±0.61	78.47±0.61	
HDL-chol. (mg/dL)	0.90 <u>+</u> 0.58	0.90 <u>+</u> 0.58	0.97 <u>+</u> 0.09	1.00 <u>+</u> 0.06	$1.00{\pm}1.00$	
LDL- chol.(mg/dL)	0.25 <u>+</u> 0.03	0.23 <u>+</u> 0.01	0.20 <u>+</u> 0.03	0.23 <u>+</u> 0.01	0.22 <u>+</u> 0.04	
CHOL (mg/dL)	1.52 <u>+</u> 0.02	1.15 <u>+</u> 0.00*	1.28 <u>+</u> 0.01*	1.31 <u>+</u> 0.01*	1.30 <u>+</u> 0.01*	

Values are expressed as Mean±SEM.*P<0.05 significantly different compared to control. Means without *are not significantly different compared to control, AST: Aspartate aminotransferase, ALP: Alkaline phosphate, ALT: alanine amino transferase, HDL-chol: high -density lipoprotein cholesterol, LDL-chol: low-density lipoprotein cholesterol; T.protein-Total protein

Table – 4

Effect of Ethanol extract of infected *P.maximum* florets on parameters of Liver and kidney functions of Sprague-dawley rats

Parameters	Control (ml)	Infected Ethanol extract (mg/kg)				
	0.5(0.5%Tween80)	100	250	500	750	
AST(i.u/L)	224.50 <u>+</u> 0.22	156.40 <u>+</u> 0.90*	138.20 <u>+</u> 9.01*	176.00 <u>+</u> 3.35*	224.40 <u>+</u> 18.62	
ALP(i.u/L)	314.60±0.19	79.72±0.31*	84.02±0.74*	99.30±1.24*	145.4±2.51*	
ALT (i.u/L)	101.90±0.58	76.40±1.19*	58.00±4.42*	43.47±2.03*	223.73±3.4	
Creatinine (mg/L)	45.15 <u>+</u> 0.10	44.00 <u>+</u> 1.06	44.01 <u>+</u> 0.96	24.51 <u>+</u> 6.79*	46.16±0.86*	
Urea(mg/dL)	10.97 <u>+</u> 0.15	7.53 <u>+</u> 0.47*	8.07 <u>+</u> 0.18*	9.43 <u>+</u> 0.33*	10.00 <u>+</u> 0.12	
Albulmin(g/dL)	33.83 <u>+</u> 0.20	40.63 <u>+</u> 0.09*	38.60 <u>+</u> 0.07*	38.80 <u>+</u> 1.29*	31.53 <u>+</u> 0.77*	
T.Protein (g/dL)	83.03 <u>+</u> 0.58	83.43 <u>+</u> 0.18	79.00 <u>+</u> 2.84	73.30 <u>+</u> 2.84	66.55 <u>+</u> 3.84*	
HDL-chol. (mg/dL)	0.90 <u>+</u> 0.58	0.90 <u>+</u> 0.58	0.97 <u>+</u> 0.09	1.00 <u>+</u> 0.06	0.43 <u>+</u> 0.04*	
LDL- chol.(mg/dL)	0.25 <u>+</u> 0.03	0.23 <u>+</u> 0.01	0.20 <u>+</u> 0.03	0.23 <u>+</u> 0.01	0.22 <u>+</u> 0.04	
CHOL (mg/dL)	1.52 <u>+</u> 0.02	1.15 <u>+</u> 0.00*	1.28 <u>+</u> 0.01*	1.31 <u>+</u> 0.01*	1.30 <u>+</u> 0.01*	

Values are expressed as Mean±SEM.*P<0.05 significantly different compared to control. Means without *are not significantly different compared to control, AST: Aspartate aminotransferase, ALP: Alkaline phosphate, ALT: alanine amino transferase, HDL-chol: high -density lipoprotein cholesterol, LDL-chol: low-density lipoprotein cholesterol; T.protein-Total protein

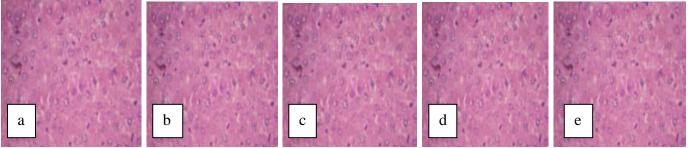

Figure – 1

Histological section of liver of rats administered with varied doses of healthy extract (a)100mgkg⁻¹,b)250mgkg⁻¹, c)500mgkg⁻¹, d)750mgkg⁻¹, e)control(no extract) (H and E stain)mag.x400

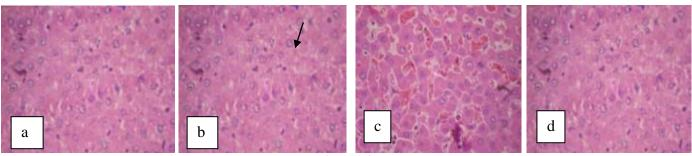

Figure - 2

Histological section of liver of rats administered with varied doses of infected extract (a)250mgkg⁻¹, b)500mgkg⁻¹, c)750mgkg⁻¹, d)control(no extract) (H and E stain)mag.x400

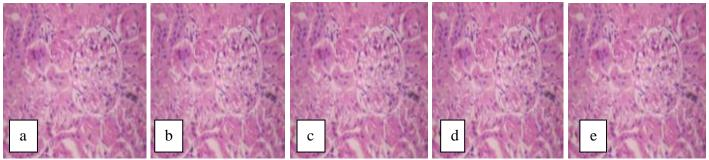

Figure – 3

Histological section of kidney of rats administered with varied doses of healthy extract (a)100mgkg-1, b)250mgkg⁻¹, c)500mgkg⁻¹, d)750mgkg⁻¹, e)control(no extract) (H and E stain)mag.x400

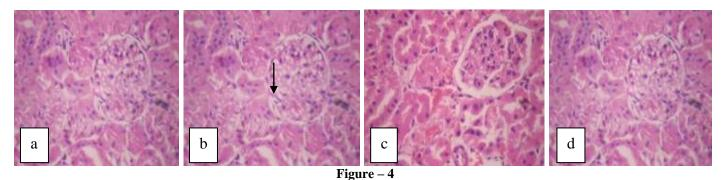

Histological section of kidney of rats administered with varied doses of infected extract (a)250mgkg⁻¹, b)500mgkg⁻¹, c)750mgkg⁻¹, d)control(no extract) (H and E stain)mag.x400